

Comparative Analysis of Structural Changes in the Neurons of the Occipital Lobe Cortex of Rats in Total and Partial Obstructive Respiratory Hypoxia

N.Ye. Maksimovich, M.A. Feduto, E.I. Bon*, S.M. Zimatkin, S.A. Sedinevskaia, N.I. Otlivanchik

Grodno State Medical University, Gorkogo St, Grodno, Republic of Belarus

*Corresponding Author: E.I. Bon, Grodno State Medical University, Grodno, Republic of Belarus.

Received Date: January 27, 2025; Accepted Date: February 07, 2025; Published Date: February 14, 2025

Citation: N.Ye. Maksimovich, M.A. Feduto, E.I. Bon, S.M. Zimatkin, S.A. Sedinevskaia, N.I. et al, (2025), Comparative Analysis of Structural Changes in the Neurons of the Occipital Lobe Cortex of Rats in Total and Partial Obstructive Respiratory Hypoxia, *J. Surgical Case Reports and Images*, 8(2); DOI:10.31579/2690-1897/237

Copyright: © 2025, E.I. Bon. This is an open access article distributed under the Creative Commons Attribution License, which permits unrestricted use, distribution, and reproduction in any medium, provided the original work is properly cited.

Abstract

Acute respiratory failure, which can be caused by airway obstruction due to various reasons, leads to the development of respiratory hypoxia, which primarily affects the brain. When studying the occipital cortex of rats under conditions of total and partial respiratory hypoxia, structural changes were revealed after 30 and 60 minutes, which were manifested in a change in the size and shape of neurons, the degree of staining of their cytoplasm. Total respiratory hypoxia lasting 30 minutes is characterized by a change in the shape of neurons in the form of a loss of sphericity with an increase in elongation, and for a 60-minute period, a decrease in the area (by 40%, $p < 0.05$) of neurons is characteristic with a simultaneous significant increase in the number of hyperchromic wrinkled neurons in both time intervals to 75% and 80%, respectively. While partial respiratory hypoxia in both studied periods led to an increase in the area (by 22% and 42%, respectively, $p < 0.05$) of neurons without changing their shape with a simultaneous increase in the number of hypochromic neurons with signs of swelling and shadow cells (up to 75% and up to 90%, respectively). These differences are due to different severity of acute oxygen deficiency.

Keywords: obstruction; hypoxia; neurons; occipital lobe

Introduction

Acute respiratory failure is a pathological condition in which normal blood gas composition is not maintained, i.e., sufficient blood oxygen saturation and carbon dioxide removal [2]. The causes of acute respiratory failure are very diverse. In particular, it may appear due to obstruction of the airways due to spasm, edema, inflammatory infiltration, obstruction by sputum, mucus, foreign body, gastric contents, etc. (obstructive respiratory failure). Acute respiratory failure leads to oxygen deficiency and, as a consequence, to the development of respiratory hypoxia, which affects all human tissues and organs, primarily the brain [3, 4, 5]. The severity of oxygen starvation of the brain depends on the degree of narrowing of the airways. Particular attention should be paid to the occipital cortex of the brain, which is responsible for the perception and processing of visual information, visual memory and orientation in an unfamiliar environment. Hypoxia of these areas can cause loss of visual function, the so-called cortical blindness [10]. Previously conducted studies of the occipital cortex of the brain under conditions of global

anoxia caused by total tracheal obstruction revealed the presence of structural changes in neurons in the form of a decrease in the area and a change in the shape (loss of sphericity and an increase in elongation) of cells, as well as a change in the degree of chromatophilia, which was manifested by a decrease in the number of normochromic neurons with a simultaneous increase in the number of hyperchromic wrinkled neurons [6, 8]. However, the processes of damage to neurons of the occipital cortex of the brain due to hypoxia of respiratory genesis caused by partial obstruction (stenosis) of the airways have not been sufficiently studied.

Objective

To conduct a comparative analysis of structural changes in neurons of the occipital cortex of rats with partial and total obstructive respiratory hypoxia.

Materials and methods of the study

The study was conducted on outbred white rats (30 males, weight 240 ± 20 g), divided into 5 groups (n=6) in compliance with the requirements of Directive of the European Parliament and of the Council No. 2010/63/EU of 22.09.2010 on the protection of animals used for scientific purposes.

The control group consisted of sham-operated rats with reproduction of all stages without tracheal stenosis (group 1). In rats of the experimental groups, obstructive respiratory hypoxia was modeled by total (groups 2, 3) or partial (groups 4, 5) compression of the trachea under intravenous thiopental anesthesia (40 mg/kg). Total obstructive respiratory hypoxia was modeled by ligating the trachea below the cricoid cartilage of the larynx with a ligature for 30 minutes (group 2) and 60 minutes (group 3). Partial obstructive respiratory hypoxia was modeled by placing a 1.5 mm diameter plastic wire on the trachea below the cricoid cartilage of the larynx, ligating the trachea in this area, and then removing the wire and collecting material after 30 minutes (group 4) and 60 minutes (group 5). Narrowing of the tracheal lumen reached 65%. The brain was quickly removed in the cold and fixed in Carnoy's fluid, after which frontal paraffin sections of the occipital lobe with a thickness of $7 \mu\text{m}$ were made and stained using the Nissl method. The location of the occipital lobe cortex was established using a stereotaxic atlas [9]. In each animal, 30

neurons of the fifth layer of the occipital lobe cortex were studied, determining their size and shape. Changes in the area and shape (form factor, elongation factor) of neurons were assessed using the Image Warp image analysis program (Bitflow, USA). In histological preparations, different types of neurons were determined by the degree of staining of their cytoplasm and their percentage content. The obtained quantitative continuous data were processed using nonparametric statistics methods, the licensed computer program Statistica 10.0 for Windows (Stat Soft, Inc., USA). The data are presented as Me (LQ; UQ), where Me is the median, LQ is the value of the lower quartile; UQ is the value of the upper quartile. Differences between the parameters of the control and experimental groups were considered reliable at $p < 0.05$ (Mann-Whitney U-test with Bonferroni correction) [1, 7].

Research Results

In the control group, the area of neurons was 220.0 (175.5 ; 264.5) μm^2 . They had a rounded shape (form factor - 0.9 (0.9 ; 0.9) units, elongation factor - 1.4 (1.2 ; 1.4) units), distinct smooth contours of the cellular and nuclear surfaces. In rats of the experimental groups, structural changes in the neurons of the occipital cortex of the brain occurred, which were manifested in a change in the size and shape of neurons, the degree of staining of their cytoplasm (Table 1).

Groups	Parameters		
	area (μm^2)	form factor (units)	elongation factor (units)
control	220,0 (175,5; 264,5)	0,9 (0,9; 0,9)	1,4 (1,2; 1,4)
anoxia 30 min	190,5 (145,5; 234,5)	0,6 (0,6; 0,6)*	2,3 (2,2; 2,4)*
anoxia 60 min	124,4 (123,4; 126,4)*#	0,6 (0,6; 0,6)*	2,4 (2,3; 2,4)*
hypoxia 30 min	268,4 (266,5; 280,3)*	0,9 (0,9; 0,9)	1,4 (1,2; 1,4)
hypoxia 60 min	312,4 (301,8; 318,2)* &	0,9 (0,9; 0,9)	1,4 (1,2; 1,4)

Note: – * – differences are significant compared to the control group ($p < 0.05$);

– # – differences are significant compared to the “anoxia 30 minutes” group ($p < 0.05$);

– & – differences are significant compared to the “hypoxia 60 minutes” group ($p < 0.05$)

Table 1: Indicators of the size and shape of neurons in the occipital cortex of rats with anoxia and hypoxia of respiratory genesis (Me (LQ; UQ))

There was no change in the area of neurons in the occipital cortex after 30 minutes of anoxia ($p > 0.05$). At the same time, a change in the shape of neurons was noted: the form factor decreased by 23% ($p < 0.05$), and the elongation factor increased by 70% ($p < 0.05$), which reflects the loss of sphericity and an increase in the elongation of perikarya. In rats with partial compression of the trachea, an increase in the area of neurons by 22% ($p < 0.05$) was noted by 30 minutes of the hypoxic period. At the same time, the form factor and elongation factor of neurons did not change ($p > 0.05$), which indicates the preservation of the shape of neurons, in contrast to changes during anoxia (total respiratory hypoxia). By 60 minutes of anoxia, the area of neurons in the occipital cortex decreased by 40% compared to the control group ($p < 0.05$) and by 35% compared to 30 minutes of anoxia ($p < 0.05$). At the same time, the form factor decreased

by 31% ($p < 0.05$), and the elongation factor, on the contrary, increased by 75% ($p < 0.05$) compared to the control group, which reflects the presence of changes in the shape of neurons, not differing from the changes in indicators during 30 minutes of anoxia ($p > 0.05$). By 60 minutes of the hypoxic period with partial compression of the trachea, the area of neurons increased by 42% compared to the control group ($p < 0.05$), which is 16% more than 30 minutes of hypoxia ($p < 0.05$), and there was no change in the shape of neurons, as evidenced by the absence of changes in the form factor ($p > 0.05$) and the elongation factor ($p > 0.05$). In the control group, up to 95% of the population of neurons in the occipital cortex of the brain were normochromic cells, and the remaining neurons were hypochromic (4%) and hyperchromic (1%) cells (Figure. 1).

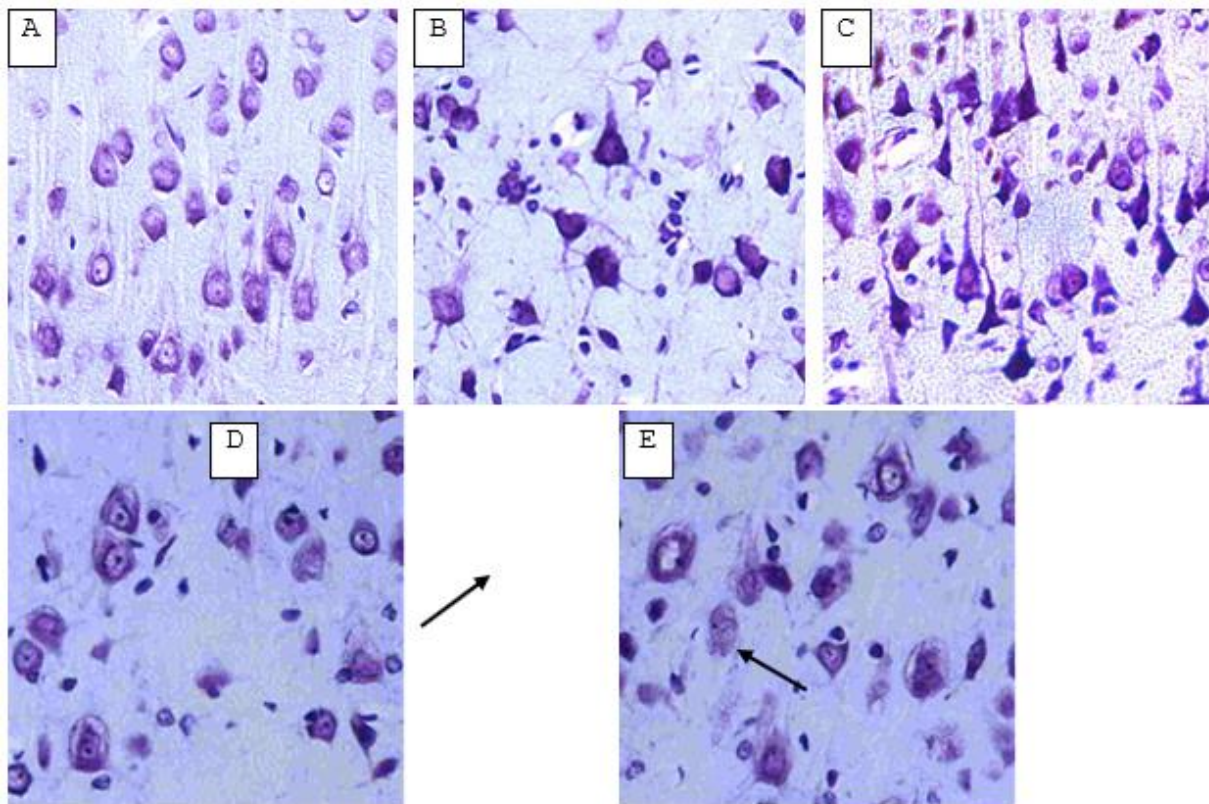

Figure 1: Neurons of the occipital cortex of rats with anoxia and hypoxia of respiratory genesis. Digital micrograph. Nissl staining. Magnifying lens x 20.

- A – control group (normochromic neurons);
- B – after 30 minutes of anoxia (hyperchromic shrunken neurons);
- C – after 60 minutes of anoxia (hyperchromic shrunken neurons);
- D – after 30 minutes of hypoxia (hypochromic neurons with signs of swelling and shadow cells (indicated by arrow));
- E – after 60 minutes of hypoxia (hypochromic neurons with signs of swelling and shadow cells (indicated by arrow)).

In contrast to the control group, hyperchromic shrunken neurons predominated in the experimental groups with anoxia in both study periods: up to 75% in the group of rats with 30-minute anoxia ($p < 0.05$) and up to 80% in the group of rats with 60-minute anoxia ($p < 0.05$), and the remaining neurons were represented by normochromic cells - up to 25% and 20%, respectively. By 30 minutes of partial hypoxia, a sharp decrease in the number of normochromic neurons (up to 10%) and a slight increase in the number of hyperchromic neurons (up to 15%) were revealed, as well as the appearance of a significant number of hypochromic neurons with signs of swelling (60%) and shadow cells (15%). After 60 minutes of partial hypoxia, normochromic neurons were not detected, and most of the cells were hypochromic neurons with signs of swelling (70%) and shadow cells (20%), while the number of hyperchromic neurons slightly decreased (up to 10%), unlike rats with 30-minute hypoxia. Thus, with total and partial obstructive respiratory hypoxia, multidirectional changes in the size and shape of neurons in the occipital lobe of the brain, and the degree of staining of their cytoplasm were noted. Anoxia lasting 30 minutes is characterized by a change in the shape of neurons in the form of a loss of sphericity with an increase in elongation, and a 60-minute period of anoxia is characterized by a decrease in the area of neurons. At the same time, a significant increase in the number of hyperchromic wrinkled neurons was observed in both time intervals of anoxia. At the same time, partial respiratory hypoxia

with residual tracheal patency of 35% in both studied periods led to an increase in the area of neurons without changing their shape with a simultaneous increase in the number of hypochromic neurons with signs of swelling and shadow cells. These differences are due to different severity of acute oxygen deficiency. In total respiratory hypoxia (anoxia), neuronal changes in the form of hyperchromia with signs of wrinkling are characteristic of coagulation necrosis, while in partial respiratory hypoxia, signs of colliquation necrosis are noted in the form of acute swelling of neurons with total chromatolysis and the formation of shadow cells.

References:

1. Batin, N. V. Computer statistical analysis of data: a teaching aid / N. V. Batin. - Minsk: Institute of training scientific personnel of the National Academy of Sciences of Belarus, 2008. - 160 p.
2. Diseases of the respiratory system / Ed. N.R. Paleev - M.: Medicine, 2000. - 728 p.
3. Bon, E. I. Modeling methods and morphofunctional markers of cerebral ischemia / E. I. Bon, N. E. Maksimovich // Biomedicine. 2018. - No. 2. - P. 59-71.
4. Gusev, E. I. Cerebral ischemia / V. I. Skvortsova // M.: Medicine - 2001. - 325 p.
5. Maksimovich, N. E. The rat brain and its response to ischemia:

- monograph / N. E. Maksimovich, E. I. Bon, S. M. Zimatkin. - Grodno: GrSMU, 2020. - 240 p.
6. Feduto, M. A. Histological disorders of neurons of the occipital cortex of the rat brain during mechanical asphyxia in dynamics / M. A. Feduto [et al.]. // Journal "News of Medical and Biological Sciences". - 2022. - Vol. 22., No. 1. - P. 93-94.
 7. Brown, B. M. Newcombe RG (2009) Non-null semi-parametric inference for the Mann-Whitney measure. Journal of Nonparametric Statistics, 743 p.
 8. Maksimovich, N. Ye. Morphological Changes in rats Cerebral Cortex Neurons during Strangulation Asphyxia/ N. Ye. Maksimovich [et al.] // Journal of Surgical Case Reports and Images. – 2024. – No. 7(1). – P.1–4.
 9. Paxinos, G. The Rat Brain in stereotaxis coordinates / G. Paxinos, C. Watson. –Tokyo: Elsevier, 1998. – 242 p.
 10. The rat nervous system / G. Paxino [et al.]. – Tokyo: Elsevier Acad. Press, 2004. – 1035 p.



This work is licensed under Creative Commons Attribution 4.0 License

To Submit Your Article Click Here:

Submit Manuscript

DOI:10.31579/2690-1897/237

Ready to submit your research? Choose Auctores and benefit from:

- fast, convenient online submission
- rigorous peer review by experienced research in your field
- rapid publication on acceptance
- authors retain copyrights
- unique DOI for all articles
- immediate, unrestricted online access

At Auctores, research is always in progress.

Learn more <https://auctoresonline.org/journals/journal-of-surgical-case-reports-and-images>