

International Journal of Clinical Case Reports and Reviews

Nermeen Feltaos *

Open Access

Case Report

Concurrent primary extranodal marginal zone lymphoma and malakoplakia in the vagina: pearls and pitfalls

Nermeen Feltaos 1*, Monalisa Sur 2

Received Date: May 21, 2024 | Accepted Date: June 10, 2024 | Published Date: July 05, 2024

Citation: Nermeen Feltaos, Monalisa Sur, (2024), Concurrent primary extranodal marginal zone lymphoma and malakoplakia in the vagina: pearls and pitfalls, *International Journal of Clinical Case Reports and Reviews*, 18(3); **DOI:10.31579/2690-4861/478**

Copyright: © 2024, Nermeen Feltaos. This is an open-access article distributed under the terms of the Creative Commons Attribution License, which permits unrestricted use, distribution, and reproduction in any medium, provided the original author and source are credited.

Abstract:

Primary lymphomas of the female genital tract are rare, representing approximately 1% of extranodal lymphomas. The most common histological subtype is diffuse large B-cell lymphoma, followed by follicular lymphoma. Extranodal marginal zone lymphoma of mucosa-associated lymphoid tissue (MALT lymphoma) in the female genital tract is rare and usually discovered incidentally. While MALT lymphoma is often linked to infections or autoimmune diseases, its cause in the female genital tract is generally unknown. On the other hand, malakoplakia is a chronic inflammatory condition resulting from an impaired histiocytic response to common bacterial infections.

In this report, we present an extremely rare case of concurrent primary MALT lymphoma and malakoplakia in the vagina of a 79-year-old woman who exhibited postmenopausal bleeding and a soft tissue mass. Tissue examination revealed malignant lymphoid cells obscured by abundant inflammatory cells interspersed with numerous blood vessels, mimicking granulation tissue. A significant diagnostic challenge lies initially in missing the concurrent presence of malignant lymphoma and malakoplakia. Therefore, we emphasize the importance of clinicopathological correlation to accurately diagnose these rare conditions.

Key words: Marginal zone lymphoma; Malakoplakia; Michalis Gutmann bodies; Granulation tissue

Introduction

Primary lymphomas of the female genital tract (PLFGT) are rare, with the ovary being the most frequently affected site, followed by the cervix, uterus, and vagina. When the disease is disseminated at presentation, it usually indicates secondary involvement of the female genital tract (FGT) [1]. MALT lymphoma of the FGT is exceedingly rare, constituting only 3-5% of all primary FGT lymphomas [2]. It predominantly affects older women, with a median age of 66 years [3]. While primary MALT lymphoma of the FGT is often an incidental finding, lymphomas generally can present as mass lesions or with abnormal vaginal bleeding [4]. In contrast, malakoplakia is a reactive process that can appear as yellow plaques or nodules, sometimes mimicking cancer [5]. Its diagnosis depends on identifying characteristic histiocytes called von Hansemann cells, which contain pathognomonic inclusions known as Michalis-Gutmann bodies [6]. In this case, the initial clinical impression suggested an epithelial malignancy. However, the absence of malignant epithelial cells during the histological examination necessitates further clinicopathological correlation to achieve a definitive diagnosis.

Case report:

A 79-year-old patient presented with postmenopausal bleeding and fatigue. Her medical history included type 2 diabetes mellitus and hypertension. No palpable lymph nodes were found during the examination. Radiological studies revealed a 6.5 cm soft tissue mass in the vagina extending to the cervix. The patient was referred to a gynecologist, and a speculum examination showed a narrow vagina with irregular and fractured mucosa. The lesion was biopsied and sent to the pathology lab.

Histological examination initially suggested a reactive process due to numerous eosinophilic histiocytes, small lymphocytes, plasma cells, and numerous blood vessels resembling granulation tissue (Figure. 1). Closer inspection revealed von Hansemann cells and Michaelis-Gutmann bodies, indicative of malakoplakia (Figure. 2). Immunohistochemistry (Figure. 3) identified diffuse clusters of CD20-positive B cells amidst CD3-positive

¹ Resident, Department of Pathology and Molecular Medicine, McMaster University, Hamilton, Ontario, Canada.

² Professor, Department of Pathology and Molecular Medicine, Juravinski Cancer Centre and McMaster University, Hamilton, Ontario, Canada.

^{*}Corresponding Author: Nermeen Feltaos, Resident, Department of Pathology and Molecular Medicine, McMaster University, Hamilton, Ontario, Canada.

reactive T cells, partially expressing BCL2 and CD43. CD10, CD5, and BCL6 were negative, but about one-third of the cells expressed cyclin D1.

Given the predominance of B lymphocytes and their diffuse clustering, a lymphoid neoplasm was suspected. The tissue was subjected to polymerase chain reaction (PCR) for B cell clonality testing and fluorescence in situ hybridization (FISH) analysis for t(11;14) to exclude Mantle cell lymphoma. PCR confirmed a monoclonal B cell population with a monoclonal IgH chain in various regions, but FISH testing failed.

Following the pathology report, the patient was treated with azithromycin for malakoplakia, resulting in the cessation of her abnormal uterine bleeding. She was also referred to a hematologist who ordered a positron

emission tomography (PET) scan for staging. The scan showed intense fluorodeoxyglucose (FDG) uptake confined to the vagina, establishing stage IE. The patient then underwent radiation therapy.

After the antibiotic treatment, a second biopsy showed a similar morphology with reduced inflammation. FISH analysis was repeated, and no evidence of mantle cell lymphoma or CCND1 rearrangement was detected, concluding a diagnosis of extranodal marginal zone lymphoma.

Upon follow-up, the patient's symptoms had resolved, and imaging studies showed no residual pelvic mass.

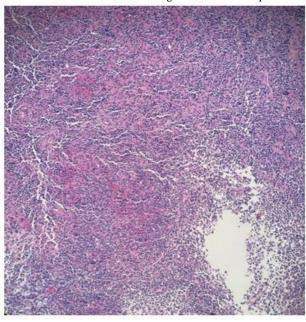

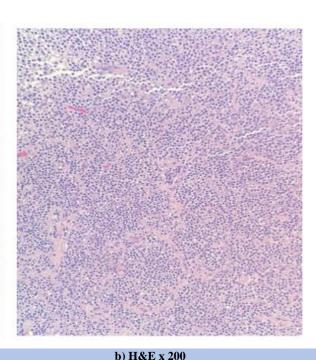

a) **H&E x 100** b) **H&E x 200** Figure 1: H&E sections, low power showing a mixture of inflammatory cells; histiocytes, plasma cells and lymphoid cells, with blood vessels.

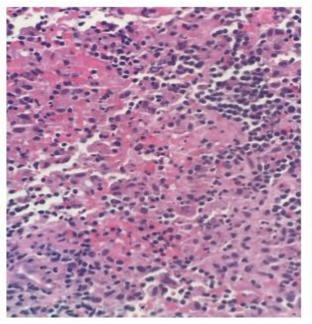

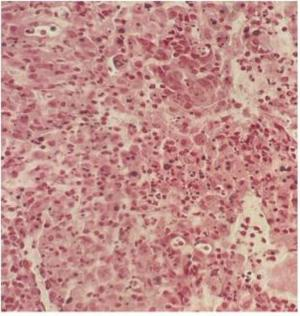

a) H&E x 400 b) Von Kossa stain x 400 Figure 2: High power sections demonstrating von Hansemann cells and Michaelis-Gutmann bodies. Yellow circles mark Michaelis-Gutmann bodies

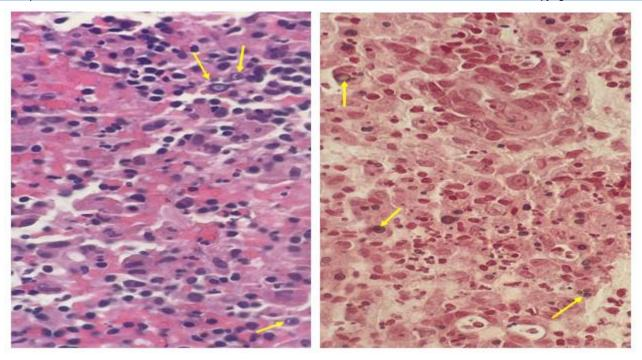

c) H&E

Figure 2: Zoomed-in pictures demonstrating von Hansemann cells and Michaelis-Gutmann bodies. Yellow arrows mark Michaelis-Gutmann bodies

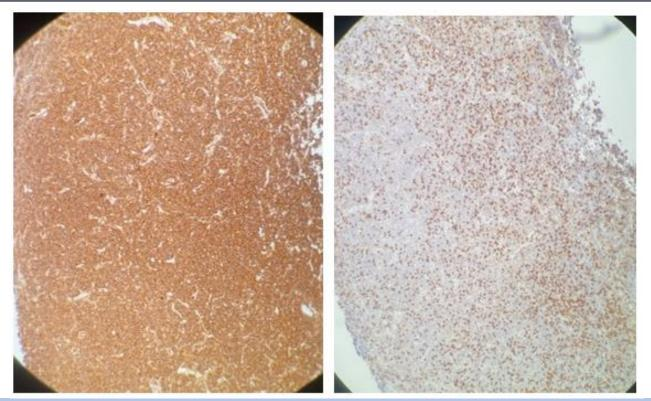

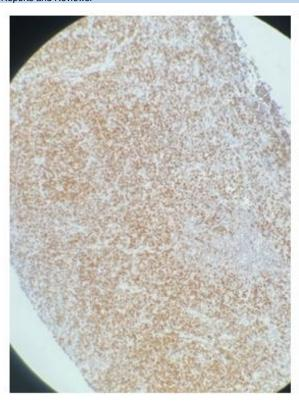

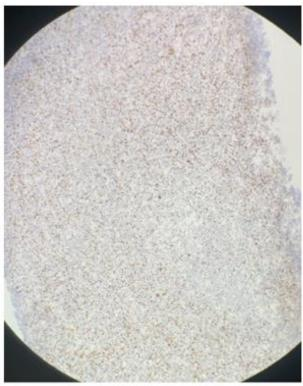

c) BCL2 shows partial expression by B cells
 d) Cyclin D1 is expressed by about 30% of the cells
 Figure 3: Immunohistochemistry of the lymphoid cells

Discussion:

Primary lymphomas of the female genital tract (PLFGT) are rare and can often mimic gynecological malignancies, posing a diagnostic dilemma [7&8]. According to the National Cancer Database, only 1.5% of extranodal non-Hodgkin lymphomas originate in the female genital tract [9]. Clinically, PLFGT present with nonspecific symptoms or abnormal vaginal bleeding, but systemic B symptoms are infrequent [3]. The prognosis for localized PLFGT is generally favorable, with radiation therapy being the recommended first-line treatment due to its high response rates and low morbidity [1].

Primary female genital tract (FGT) MALT lymphoma is an indolent disease, and the stimulus for its development is generally unknown. However, it can be associated with infections or autoimmune diseases. similar to MALT lymphoma in other locations. For instance, Noack et al. reported a case of tubal marginal zone lymphoma (MZL) with salpingitis [10], and Magnoli et al. described a case of endometrial MALT lymphoma associated with rheumatoid arthritis [11]. Diagnosing MALT lymphoma requires histological identification of proliferative monoclonal CD5-, CD10- marginal zone B cells in diffuse and vaguely nodular patterns. Clonality can be confirmed by immunophenotyping or gene rearrangement studies [4]. It is crucial to differentiate indolent MALT lymphoma from more aggressive lymphomas requiring intense therapy. Cyclin D1 is typically expressed in mantle cell lymphoma due to CCND1 rearrangement and can stain histiocytes, serving as an internal control. In our case, cyclin D1 expression in a subset of cells necessitated additional molecular testing for CCND1 to rule out mantle cell lymphoma, which requires systemic chemotherapy. Aberrant cyclin D1 staining in MZL, though rare, can occur [12].

Malakoplakia was first described by David Paul von Hansemann in 1901 and later reported by Leonor Michaelis and Carl Gutmann [13]. It is a chronic granulomatous disease caused by bacterial infection, impaired systemic immune response, and impaired local macrophage response [5].

While the urinary tract, particularly the bladder, is the most common site of malakoplakia, involvement of the FGT is rare [13]. FGT malakoplakia may present with abnormal vaginal bleeding, as seen in our patient, who experienced cessation of bleeding after receiving azithromycin [14].

Histologically, malakoplakia is characterized by sheets of large histiocytes with foamy pink cytoplasm, von Hansemann cells, and Michaelis-Gutmann bodies. These bodies result from phagolysosomal fusion and subsequent mineralization and can be highlighted by the von Kossa stain (Figure. 2) [15]. Despite its rarity, the association of malakoplakia with lymphoma has been documented in the literature [15-17].

Conclusion:

PLFGT are not commonly encountered and should be considered in the differential diagnosis alongside more common gynecological lesions. Early diagnosis is challenging and requires integrating all available information and ancillary tests. Clinicopathological correlation is crucial for a definitive and accurate diagnosis.

We propose some key points to avoid misdiagnosis and guide clinicians toward appropriate treatment. Granulation tissue usually results from prior insults such as malignancies, radiation therapy, and injuries. A rapidly growing mass is often indicative of a neoplastic process. A lymphocyte-abundant lesion without neutrophils suggests a process beyond what is typical for malakoplakia. Confluent staining of CD20, which marks B cells, implies a lymphoproliferative process.

Pathologists can better differentiate between PLFGT and other gynecological conditions by paying close attention to these factors, ensuring timely and accurate treatment.

References:

- 1. Yoshinaga, K., et al. (2004). A case of primary mucosaassociated lymphoid tissue lymphoma of the vagina. *Human Pathology*, 35(9), 1164–1166.
- 2. Kosari, F., et al. (2005). Lymphomas of the female genital tract: A study of 186 cases and review of the literature. *The American Journal of Surgical Pathology*, 29(11), 1512–1520.
- Nasioudis, D., et al. (2017). Primary lymphoma of the female genital tract: An analysis of 697 cases. *Gynecologic Oncology*, 145(2), 305–309.
- Judith A. Ferry, et al. Haematolymphoid proliferations and neoplasia. In: WHO Classification of Tumours Editorial Board. Female genital tumours [Internet]. Lyon (France): International Agency for Research on Cancer; 2020. (WHO classification of tumours series, 5th ed.; vol. 4).
- Patel, D. B., et al. (2021). Vaginal Malakoplakia: Cancer Mimicking Infection - A Case Review and Review of Literature. Infectious Diseases in Clinical Practice (Baltimore, Md.), 29(4), E230–E235.
- Kogulan, P. K., et al. (2001). Malakoplakia Involving the Abdominal Wall, Urinary Bladder, Vagina, and Vulva: Case Report and Discussion of Malakoplakia-Associated Bacteria. International Journal of Gynecological Pathology, 20(4), 403– 406.
- 7. Vijayakumar, S., et al. (2016). Primary gynecological non-Hodgkin's lymphoma: A differential diagnosis of a pelvic mass. Gynecologic Oncology Reports, 18, 29–31.
- Bhagat, N., et al. (2019). Primary non-Hodgkin's lymphoma of the vagina (PNHLV): a gynaecologist's enigma. BMJ Case Reports, 12(5), e228544.

- 9. Trenhaile, T. R., and Killackey, M. A. (2001). Primary pelvic non-hodgkin's lymphoma. Obstetrics and Gynecology (New York. 1953), 97(5), 717–720.
- Noack, F., et al. (2002). Primary Extranodal Marginal Zone B-Cell Lymphoma of the Fallopian Tube. *Gynecologic Oncology*, 86(3), 384–386.
- Magnoli, F., et al. (2016). Primary Extranodal Marginal Cell Lymphoma, MALT Type, of the Endometrium Arising in a Patient with Rheumatoid Arthritis: Report of a Case. *International Journal of Gynecological Pathology*, 35(4), 327–332.
- 12. Rymkiewicz, G., et al. (2006). Unusual cyclin D1 positive marginal zone lymphoma of mediastinum. Medical Oncology (Northwood, London, England), 23(3), 423–428.
- Waisman, J. (2007). Malakoplakia outside the urinary tract. Archives of Pathology & Laboratory Medicine (1976), 131(2), 297–300.
- Kiely, N. P., et al. (2018). A novel cause of postmenopausal bleeding in an immunosuppressed patient. *BMJ Case Reports*, bcr-2018-225642.
- 15. Skinnider, B. F., et al. (1999). Primary non-Hodgkin's lymphoma and malakoplakia of the vagina: A case report. Human Pathology, 30(7), 871–874.
- Al Hawashim, N., and Al Akwaa, A. (2009). Coexistence of malakoplakia and multifocal diffuse large B cell lymphoma of colorectum. Colorectal Disease, 11(1), 99–100.
- 17. Matsuda, I., et al. (2014). Primary extranodal marginal zone lymphoma of mucosa-associated lymphoid tissue type with malakoplakia in the urinary bladder: A case report. *International Journal of Clinical and Experimental Pathology*, 7(8), 5280–5284.



This work is licensed under Creative Commons Attribution 4.0 License

To Submit Your Article Click Here:

Submit Manuscript

DOI:10.31579/2690-4861/478

Ready to submit your research? Choose Auctores and benefit from:

- > fast, convenient online submission
- > rigorous peer review by experienced research in your field
- > rapid publication on acceptance
- > authors retain copyrights
- > unique DOI for all articles
- immediate, unrestricted online access

At Auctores, research is always in progress.

Learn more https://auctoresonline.org/journals/international-journal-of-clinical-case-reports-and-reviews