Case Report

Lower Limb Elephnatiasis Nostras Verrucosa: Excision with full thickness skin grafting with aid of dermal regeneration template

Ahmad Nassar

23, Rue Georges Bizet. 75116 Paris, France.

*Corresponding Author: Ahmad Nassar, 23, Rue Georges Bizet. 75116 Paris, France.

Received Date: April 15, 2024 | Accepted Date: May 09, 2024 | Published Date: July 09, 2024

Citation: Ahmad Nassar, (2024), Lower Limb Elephnatiasis Nostras Verrucosa: Excision with full thickness skin grafting with aid of dermal regeneration template, *International Journal of Clinical Case Reports and Reviews*, 18(3); **DOI:10.31579/2690-4861/447**

Copyright: © 2024, Ahmad Nassar. This is an open-access article distributed under the terms of the Creative Commons Attribution License, which permits unrestricted use, distribution, and reproduction in any medium, provided the original author and source are credited.

Abstract:

Elephnatiasis Nostras Verrucosa (ENV) is a rare clinical condition, a progressively disfiguring disorder characterized by verrucous, nodules and cobblestone-like papules associated with non-pitting edema of the lower extremities. Histopathology is characterized by epidermal hyperkeratosis and dermal fibrosis.

We report the history of a 32-year-old man who presented with 5 years history of right lower limb edema covered by nodular and papular skin lesions. Proper investigations put the diagnosis of ENV. The patient was successfully treated by debridement followed by skin graft using the technique of dermal regeneration. Management of ENV remains challenging. In the absence of randomized controlled trials on the best modalities of treatment, it is important to report such rare cases and their treatment outcome.

Key words: ionizing radiation; radiation-induced eye impairment; radiotherapy; radiation incidents; post-irradiation eye reactions

Introduction

Elephantiasis nostras verrucosa (ENV), a non-filarial obstruction of the lymphatic channels, is a debilitating complication of chronic lymphedema (1). Multiple factors such as surgery, tumor, scleroderma, radiation, trauma, recurrent soft tissue infections, obesity and congestive heart failure can lead to lymphatic obstruction (1, 2, 5). ENV is characterized by diffusely scattered, verrucous, cobblestone-like papules and nodules, associated with non-pitting edema of the lower extremities (3). The management of ENV is often challenging. There is no universal consensus for a defined treatment strategy. A different type of medical and surgical treatment procedures has been proposed (4).

Case presentation:

A 32-y-old man, previously healthy, presented to outpatient clinic for a 5year history of right lower limb edema followed by the appearance of multiple skin lesions on the right leg and right foot.

There is no skin pain or pruritus. He denied fever, chills, weight loss, gastro-intestinal or respiratory symptoms. No travel history to note. Past medical history was significant for complicated recurrent cellulitis that have been treated by debridement and skin autograft applications, while family history was insignificant. In our hospital, vital signs were within normal range.

Physical examination showed non-pitting right lower limb edema with multiple exophytic, mossy, cobblestone like papules and nodules covering the edematous skin (Figure 1,2).

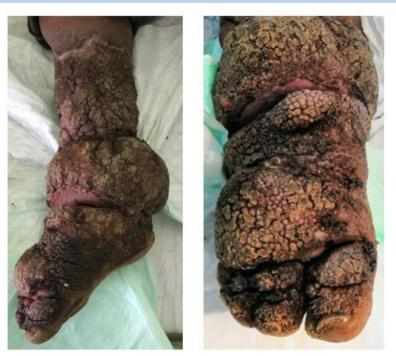

Laboratory investigation revealed: erythrocyte sedimentation rate = 37 (NL<20 mm/h); C- reactive protein = 35.6 (NL <5mg/l) and albumin = 2.75 (NL= 4 g/dl). Other laboratory values including complete blood count and liver function tests were within normal range.

Figure 1: crust and cobblestone-like papulonodules on the right leg and foot **Figure 2**: foot deformities due to superimposed hyperkeratotic papulonodules with a vertucose or cobblestone-like appearance

Lower extremity MRI showed severe lobulated thickening of the skin and subcutaneous fat with diffuse stranding, decreased space between the anterior and posterior muscle compartments with moderate atrophy of the muscles were noted. These findings were compatible with the picture of chronic calcific fasciitis. In addition, lower extremity arterial Doppler confirmed the absence of stenosis of femoral, anterior and posterior tibial arteries.

An incisional skin biopsy (figure 3) from lesion showed acanthosis and hyperkeratosis of the epidermis, associated with dermal hypertrophy with mild perivascular lymphocytic exudate concentrated around ectatic lymphatics (Figure 4,5).

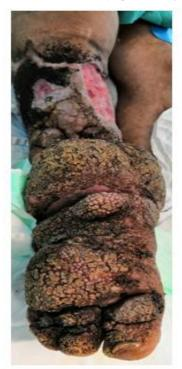

Figure 3: incisional skin biopsy of the right leg

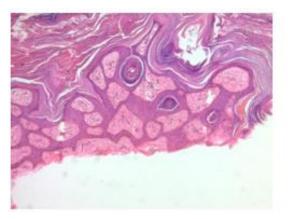

Figure 4: epidermal hyperplasia

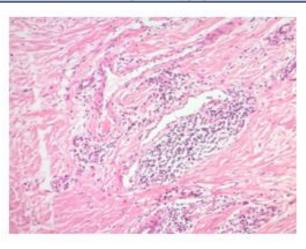

Figure 5: Dermal edema, lymphocyticin filtrate

Thus, we made the diagnosis of non-filarial ENV following recurrent soft tissue infections of the concerned area of the body.

The patient was hospitalized, several successive debridement procedures have been carried out. All the skin layers, from the legs to the dorsal side of the foot including spaces between toes, were removed until the aponeurosis of the muscle. These procedures were followed by the application of a vaccum dressing to be changed every 5 days (figure 6).

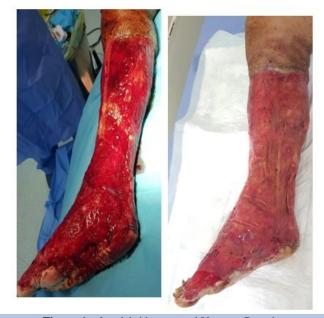

Figure 6: after debridement and Vacuum Dressing Figure 7: Application of Integra

Clinical Case Reports and Reviews.

Healthy granulation tissue was observed days later. Then, the patient was prepared for the dermal regeneration technique known as ''integra'' (figure 7). It was carried out in 2 phases. Firstly, the integra template was applied circumferentially from the leg to the dorsal aspect of the foot. The first dressing change was made 5 days later, followed by changes twice a week. After 3 weeks, the silicone layer of integra was removed and replaced successfully by a skin autograft from the thighs (figure 8).

The patient was observed after 1 month with acceptable result (Figure 9).

Eight months later, we observed a remission of the total skin treated by integra while there was a recurrence between the toes of the right foot not covered by this procedure (figure 10).

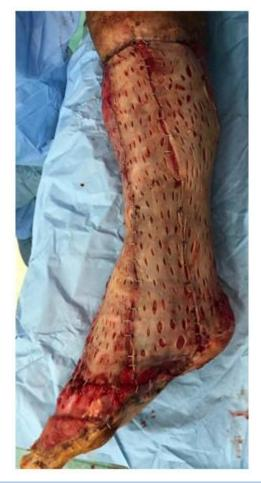

Figure 8: directly after skin graft from the Thigh

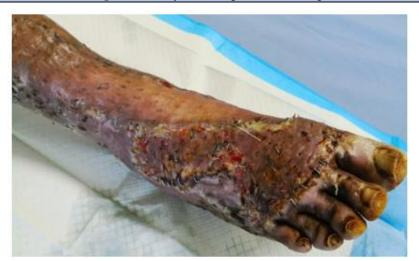

Figure 9: 1 month post skin graft

Figure 10: months post skin graft, remission of the total skin treated by integra while there was a recurrence between the toes of the right foot not covered by this procedure

Discussion:

Elephantiasis nostras verrucosa, a rare complication of chronic lymphedema, can lead to severe disfigurements of the affected body parts [5]. The exact incidence and prevalence is not determined. The lower extremities are most commonly affected but other localizations have been reported [3].

The exact pathogenesis underlying ENV remains unknown. Induction of fibroblast proliferation, disturbance of the local immune response and predominant TH-17 population were mentioned in the literature [7, 8]. Histopathology is marked by hyperkeratosis and papillomatosis of the epidermis associated with dermal or subcutaneous fibrosis giving a verrucous appearance [5,6]. Diagnosis is made clinically where Skin biopsy is indicated to rule out a malignant process [4]. Differential diagnosis of ENV may include filariasis, papillomatosis cutis carcinoides, lipodermatosclerosis, chromoblastomycosis and papular mucinosis [4]. Our patient has a unilateral presentation probably due to history of recurrent soft tissue infection. ENV is a difficult disorder to treat. Much of what is written is based on published case reports and case series. Extenuating lymphedema is of great significance in the initial management of patients [4]. Conservative measures including compression dressing and weight loss can in turn improve the skin surface [9]. Concerning the medical options, oral retinoids at daily dose of 0.6-0.75 mg/kg for several weeks has been reported to be beneficial in the management of ENV [4]. Polat M et al. reported a case of a 64-year-old man with erythrodermic psoriasis and ENV in whom the lesions were cured almost completely after low dose acitretin treatment [10]. Topical retinoids and topical keratolytics were also given with low level of clinical evidence [4]. On the other hand, the role of antibacterial agents is not well established [10]. For resistant cases, surgical debridement may represent an applicable selection.

Some surgeons preferred the preparation of the skin by topical keratolytics to soften the surface prior to the operation [4]. Although the risk of recurrence is unrecognized since the underlying pathology was not specially managed. Recently, Sancho AQ et al described a case of ENV successfully treated with CO2 laser [7].

Our patient has already had operations based on debridement followed by skin grafting. However, recurrences were noted. For that, a multidisciplinary team bringing together grouping dermatological, vascular, orthopedic, and plastic surgery was held to discuss the best way to manage the situation of the patient. The decision regarding medical treatment composed of oral retinoids has been excluded given their side effects with the need for regular follow monitoring of the blood test. Also the local treatments and the laser therapy were suspended for their low level of evidence. Since the surgical treatment is effective. It represents a good option but with unknown risk of recurrence. The decision was to proceed with the use of dermal regeneration template. First introduced in 1981 by Burke and Yannas [13].

Basically, integra is a system consisting of two layers of skin regeneration. The outer layer, composed of thin silicon film, works as a barrier to cover the wound. And the inner layer, constructed of crosslinked collagen fibers, is the matrix to regenerate the dermal layer of the skin [13]. Once the dermal skin has been regenerated, the silicon layer is removed and replaced by a thin epidermal skin graft to achieve a fullthickness skin equivalent [12]. The new collagen is histologically indiscernible from normal dermal collagen [11]. Integra is available in large quantities. Also, the process is simple and reliable. It seems to represent a new alternative in reconstructive surgery [12]. Dantzer et al displayed a series of 31 patients who underwent artificial dermis, results were considered good in 28 cases after a period of 6 months to 4 years of follow-up [12]. Otherwise, the requirement of two operations, detachment of silicon layer, skin infections, disease recurrence and high price represent the disadvantages of integra [12,14]. To consider this technique more effective than debridement alone, we need comparative studies in the future. In our patient, no recurrence was detected in the area treated by integra followed by graft compared to the area treated only by graft To our knowledge, this is the first case of ENV treated by dermal regeneration template.

Conclusion:

Elephantiasis nostras verrucosa is a progressively disfiguring disease. Management is challenging due the lack of randomized trials, we think that Dermal regeneration template gives good result for the healing of ENV. presentation of such cases may be helpful by sharing experience with different modalities of treatment.

Reference

- Dean, S.M., Zirwas, M.J., & Horst, A.V. (2011). Elephantiasis nostras verrucosa: an institutional review of 21 cases. *Journal of the American Academy of Dermatology*, 64, 1104-1110. [PMID 21440328]
- Lee, K.R., Bershow, A., & Crowson, A.N. (2018). Elephantiasis nostras verrucosa secondary to scleroderma. *Cutis*, 102, E4-E6. [PMID 30893402].
- Sisto, K., & Khachemoune, A. (2008). Elephantiasis nostras verrucosa: a review. *American Journal of Clinical Dermatology*, 9, 141. [PMID 18429642].
- Sisto, K., & Khachemoune, A. (2008). Elephantiasis nostras verrucosa: a review. *American Journal of Clinical Dermatology*, 9(3), 141-146.
- 5. Liaw, F.Y., Huang, C.F., Wu, Y.C., & Wu, B.Y. Elephantiasis nostras verrucosa: swelling with verrucose appearance of lower limbs.
- 6. Schissel, D.J., Hivnor, C., & Elston, D.M. Elephantiasis nostras verrucosa. *Cutis*, 62(2), 77-80 (1998).
- De Quintana Sancho, A., Reguero Del Cura, L., Armesto Alonso, S., & González López, M.A. Treatment of Elephantiasis Nostras Verrucosa with CO2 Laser.
- 8. Wang, Q., Yang, Y., Wu, F., Yan, J., & Yu, N. Predominant Thelper 17 skewing in elephantiasis nostras verrucosa.
- 9. Moussa, Y., Moussa, M., & Abou Chakra, M. Penoscrotal Elephantiasis nostras verrucosa: A case report and literature review.
- 10. Marasca, C., Mascolo, M., Ferrillo, M., Masarà, A., Annunziata, M.C., Iacobelli, A., & Fabbrocini, G. Acitretin may improve symptoms and exudation in patients affected by elephantiasis nostras vertucosa: Report of a case.
- Moiemen, N.S., Vlachou, E., Staiano, J.J., Thawy, Y., & Frame, J.D. Reconstructive Surgery with Integra Dermal Regeneration Template: Histologic Study, Clinical Evaluation, and Current Practice. *Plastic and Reconstructive Surgery*, 117(7S), 160S-174S.
- 12. Dantzer, E., & Braye, F.M. (2001). Reconstructive surgery using an artificial dermis
- 1. (Integra): results with 39 grafts. *Plastic and Reconstructive Surgery*, 54(8), 659–664.
- 13. Burke, J.F., Yannas, I.V., Quinby, W.C. Jr, Bondoc, C.C., & Jung, W.K. (1981). Successful use of a physiologically acceptable artificial skin in the treatment of extensive burn injury. *Annals of Surgery*, 194(4), 413-428.
- 14. Unglaub, F., Ulrich, D., & Pallua, N. (2005). [Reconstructive surgery using an artificial dermis (Integra): results with 19 grafts]. *Zentralblatt für Chirurgie*, 130(2), 157-161. [Article in German].

Auctores Publishing LLC – Volume 18(3)-447 www.auctoresonline.org ISSN: 2690-4861



This work is licensed under Creative Commons Attribution 4.0 License

Submit Manuscript

To Submit Your Article Click Here:

DOI:10.31579/2690-4861/447

Ready to submit your research? Choose Auctores and benefit from:

- ➢ fast, convenient online submission
- > rigorous peer review by experienced research in your field
- rapid publication on acceptance
- > authors retain copyrights
- > unique DOI for all articles
- immediate, unrestricted online access

At Auctores, research is always in progress.

Learn more <u>https://auctoresonline.org/journals/international-journal-of-</u> <u>clinical-case-reports-and-reviews</u>